Endometrio iperplastico



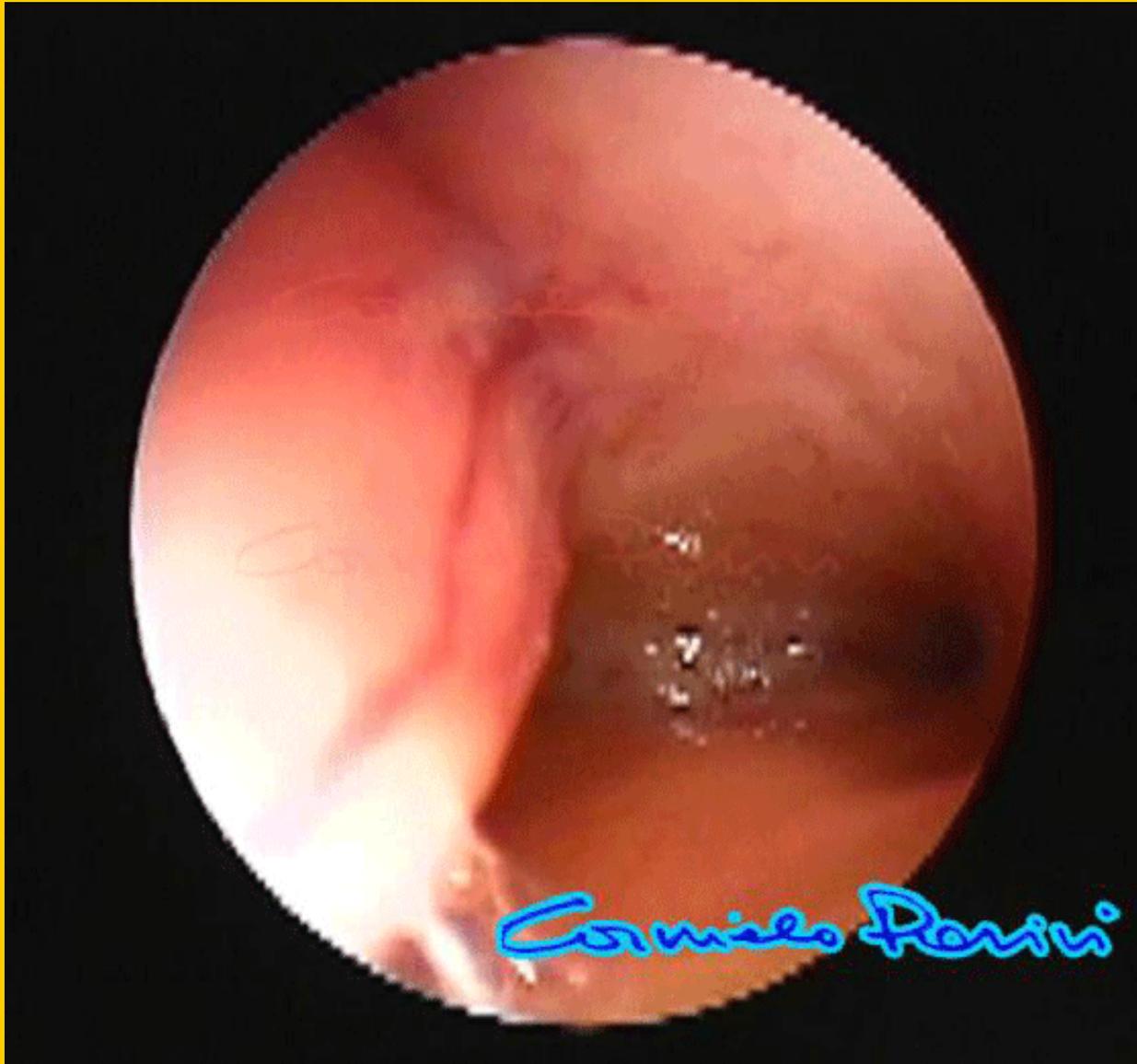

Polipo endometriale



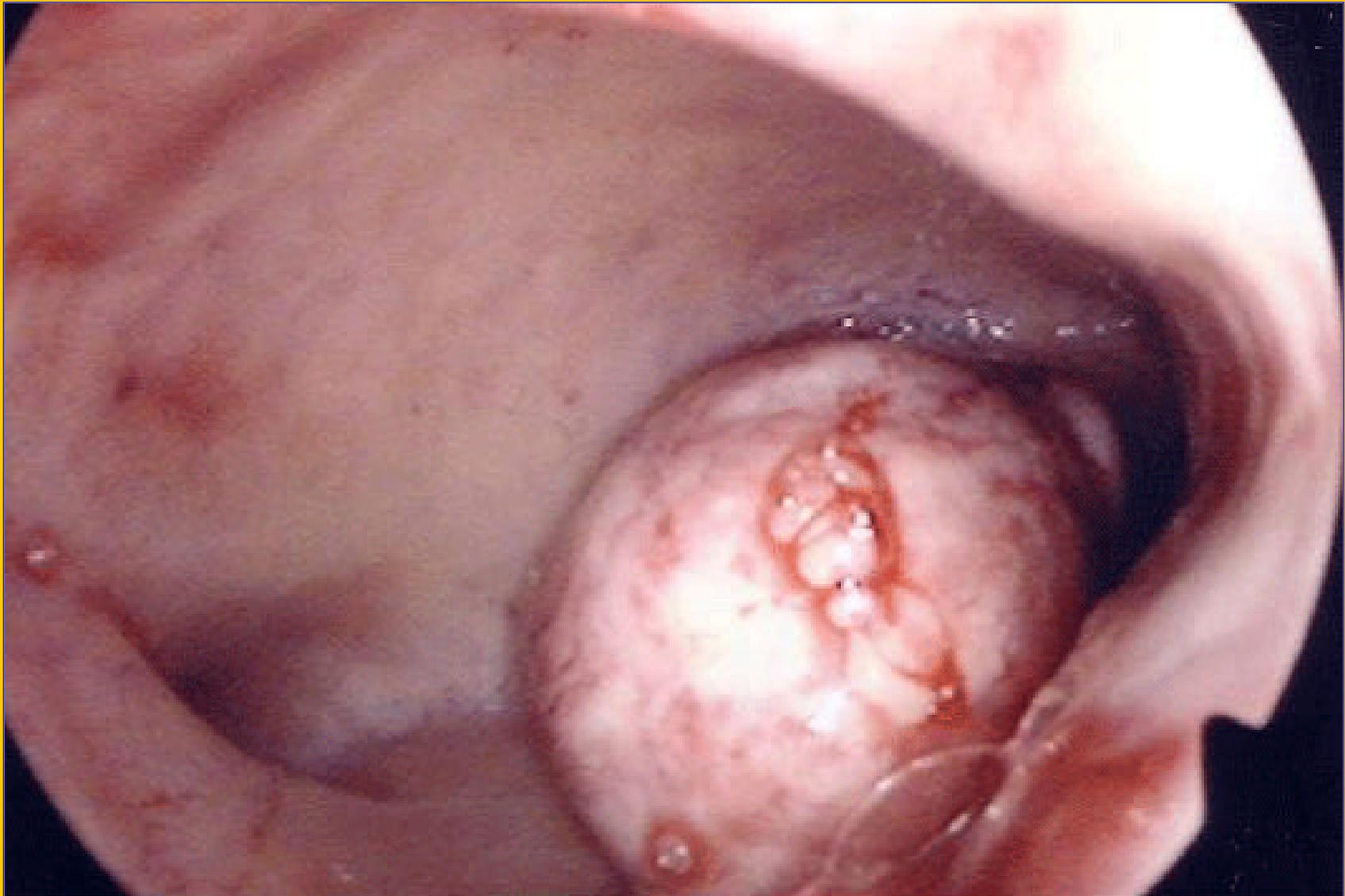

Mioma endocavitario G0



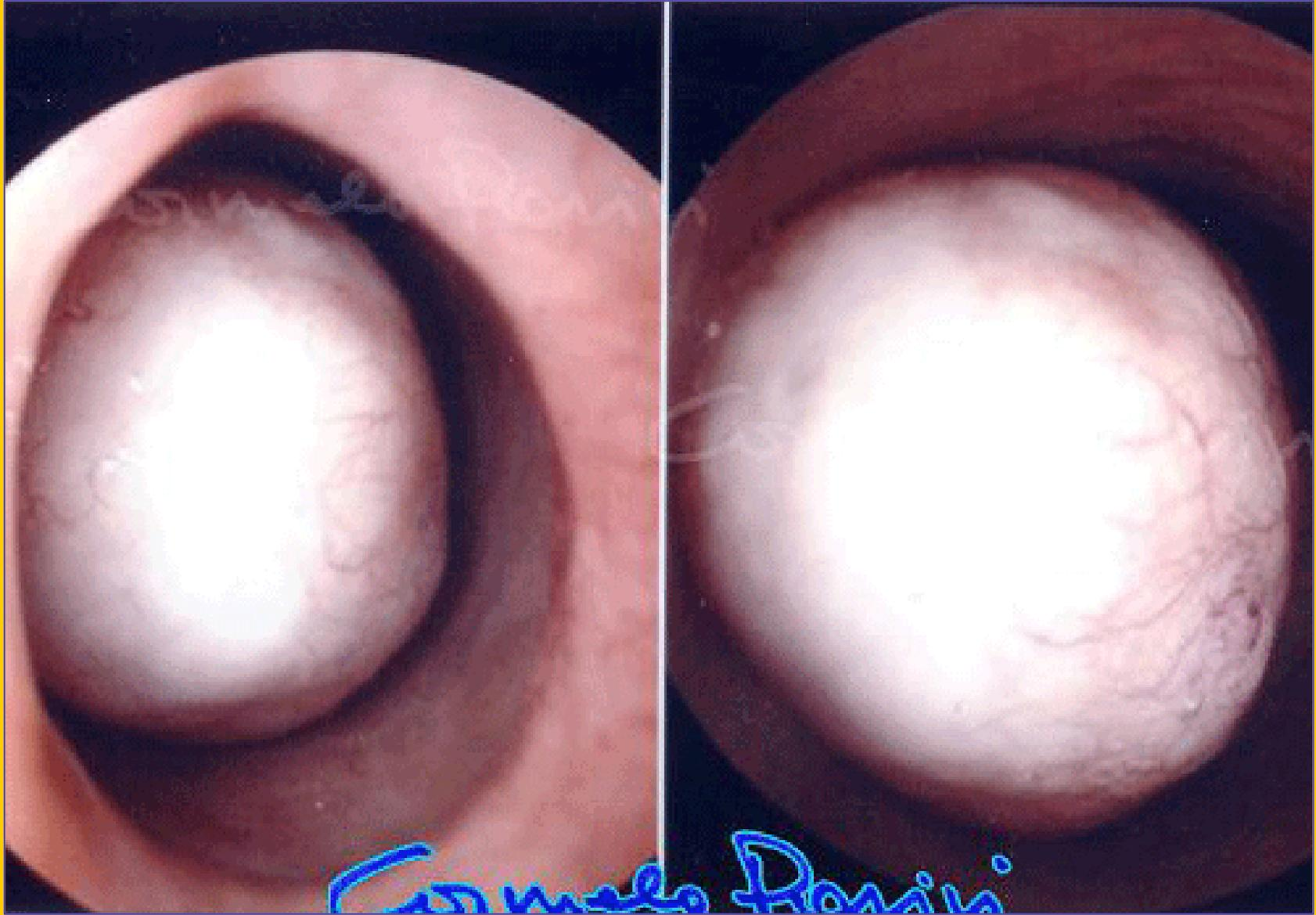

Mioma endocavitario G0



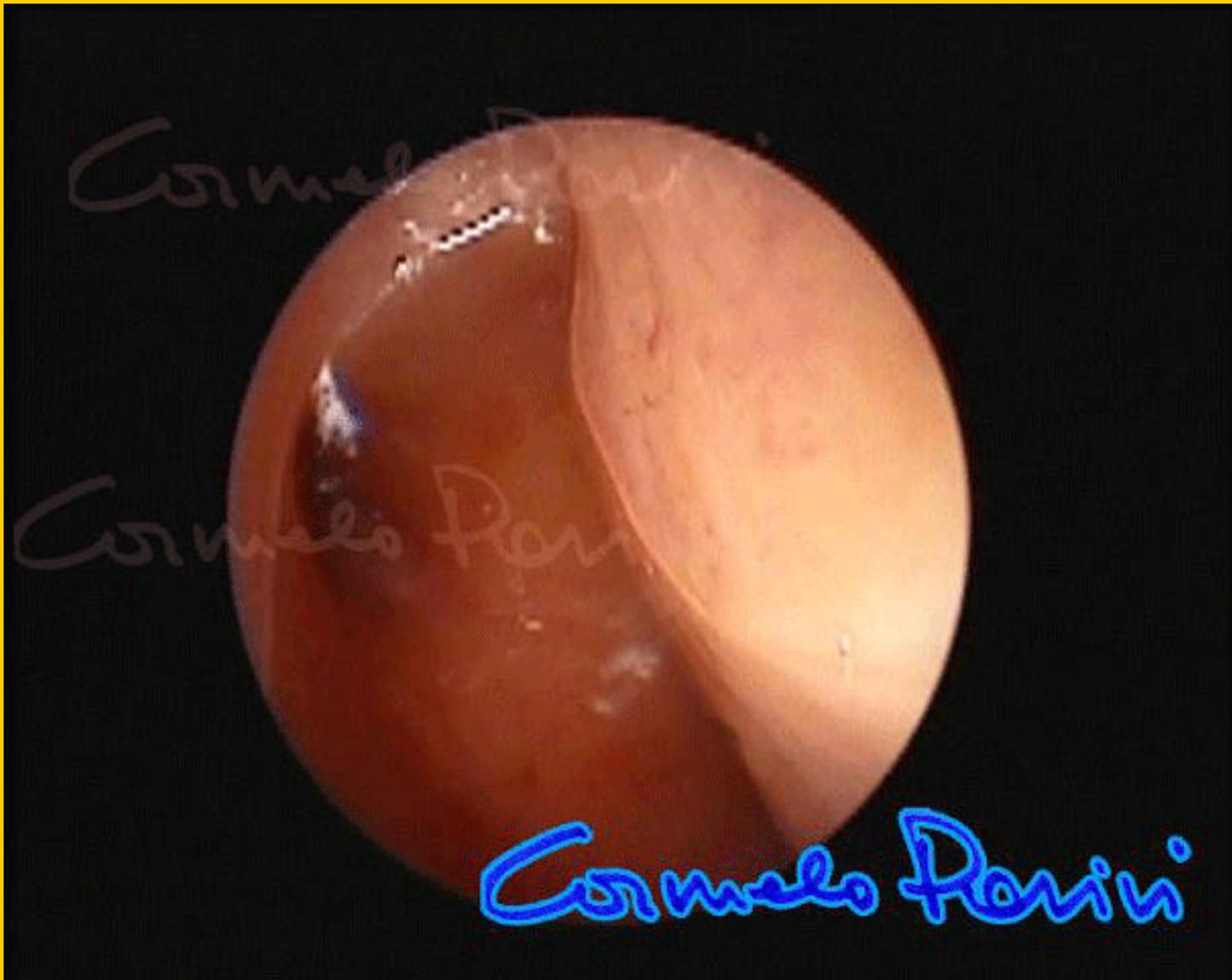

Mioma a prevalente sviluppo sottomucoso (G 1)



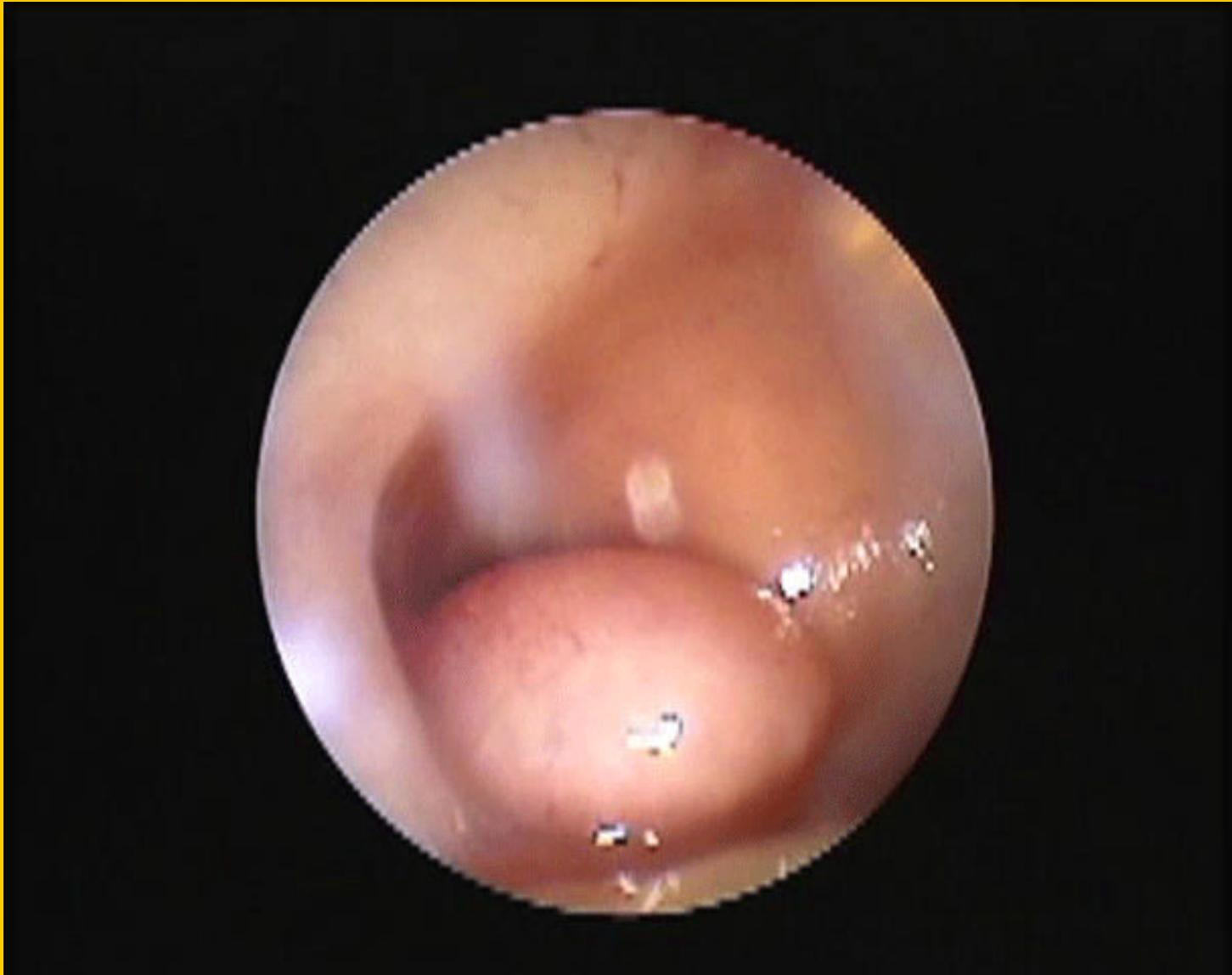

Polipo endometriale



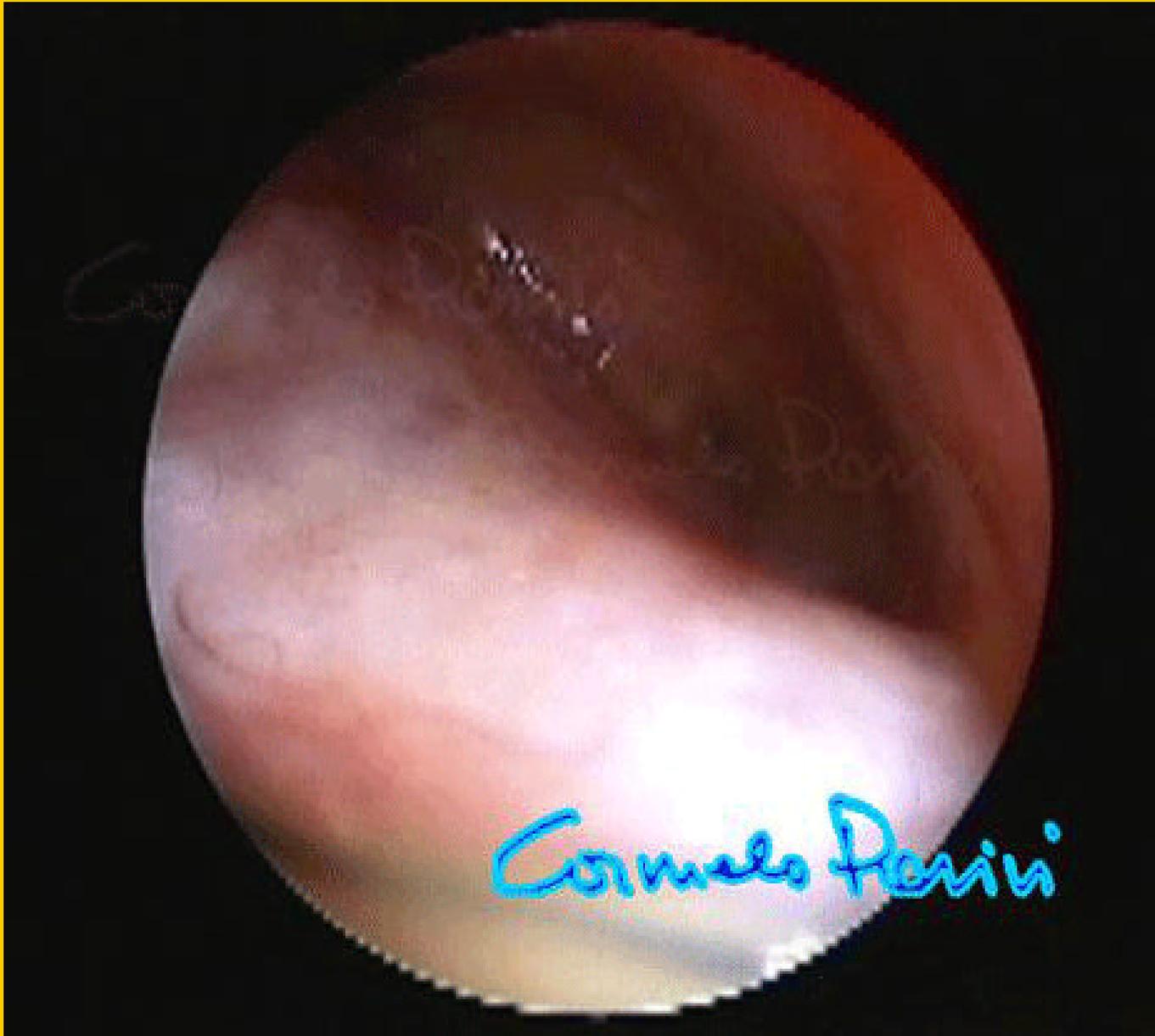

Polipo endometriale



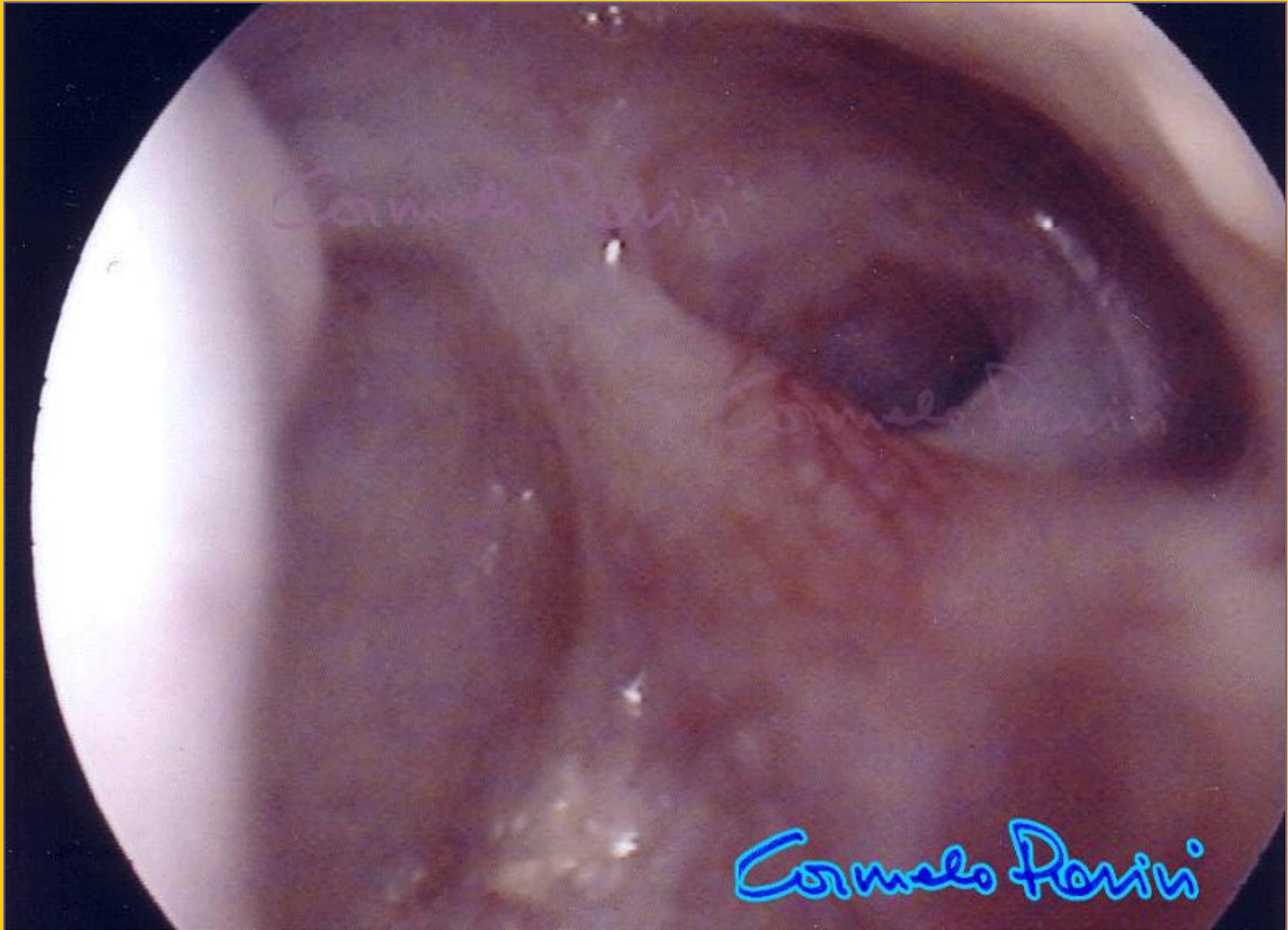

Sinechia



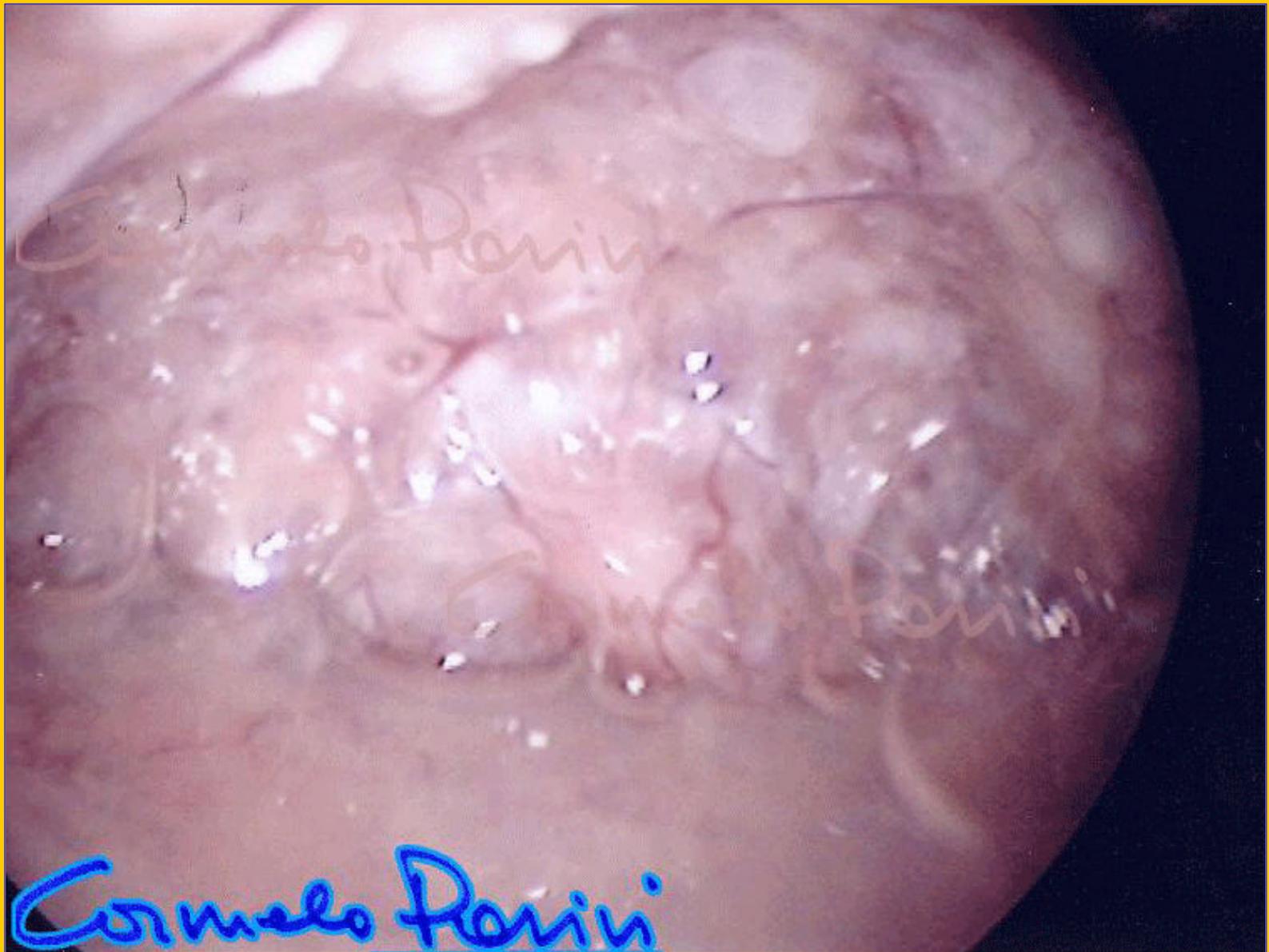

Atrofia cistica: terapia con Tamoxifene



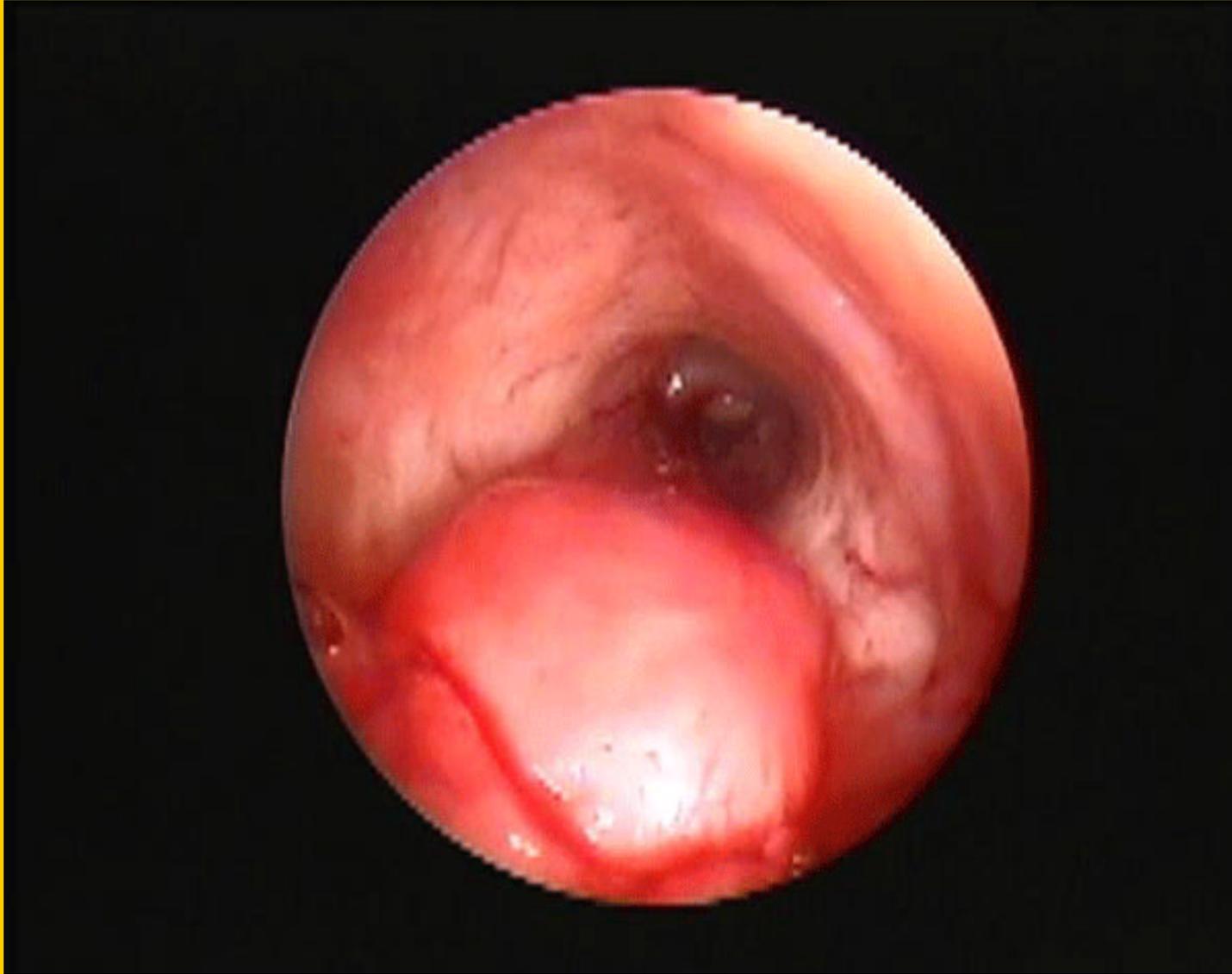

Polipo canale cervicale



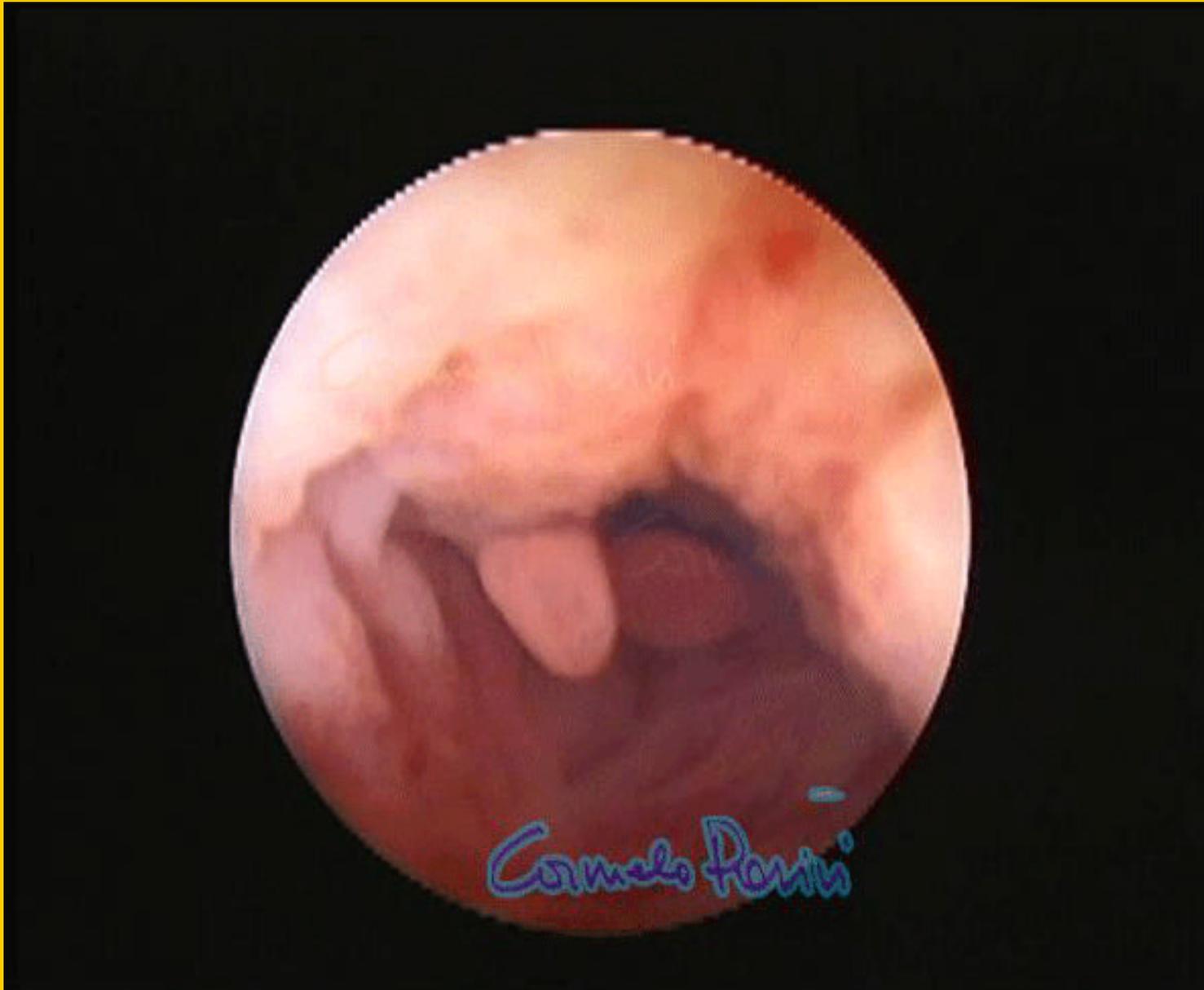

Poliposi cervicale



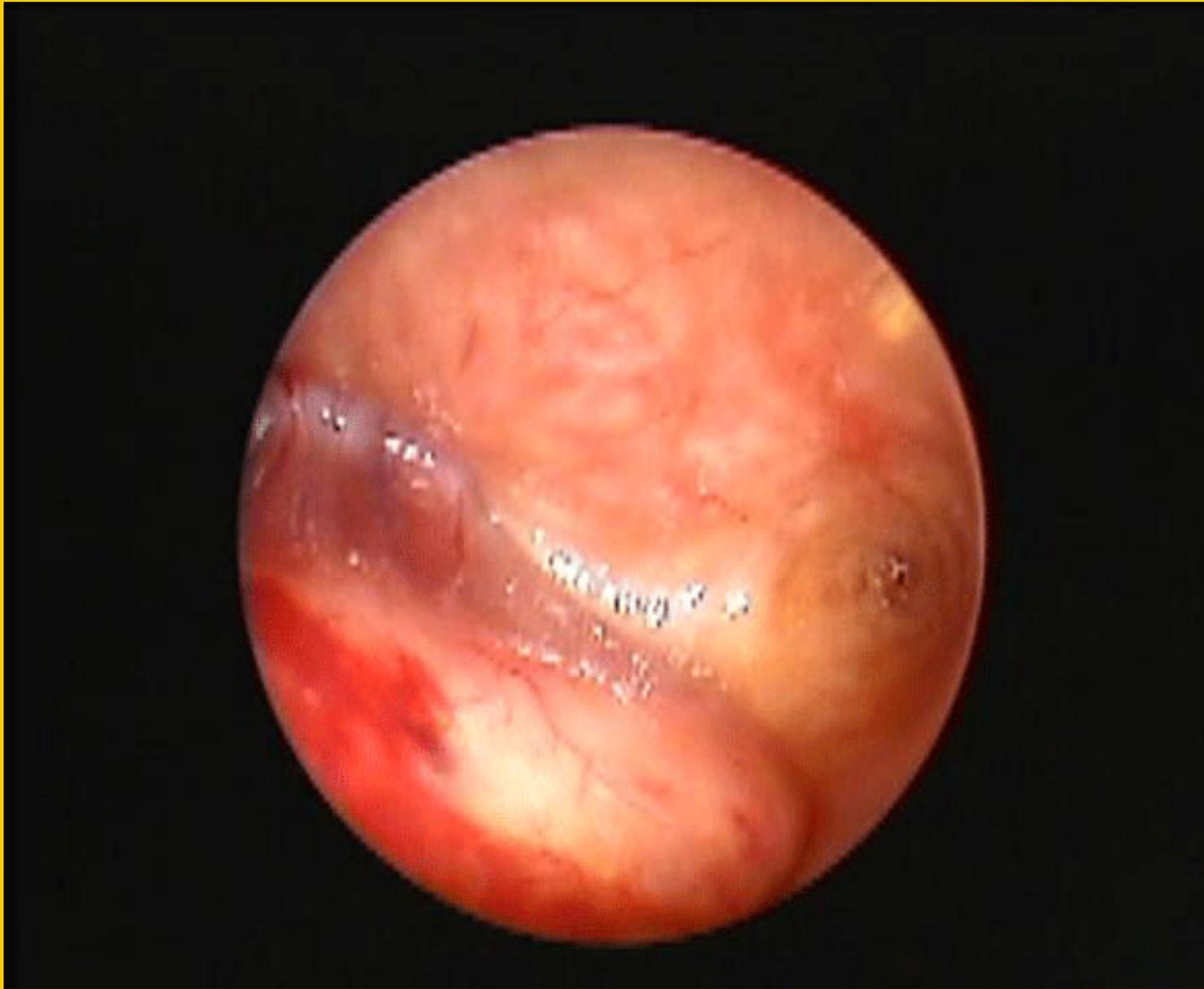

Polipo endometriale



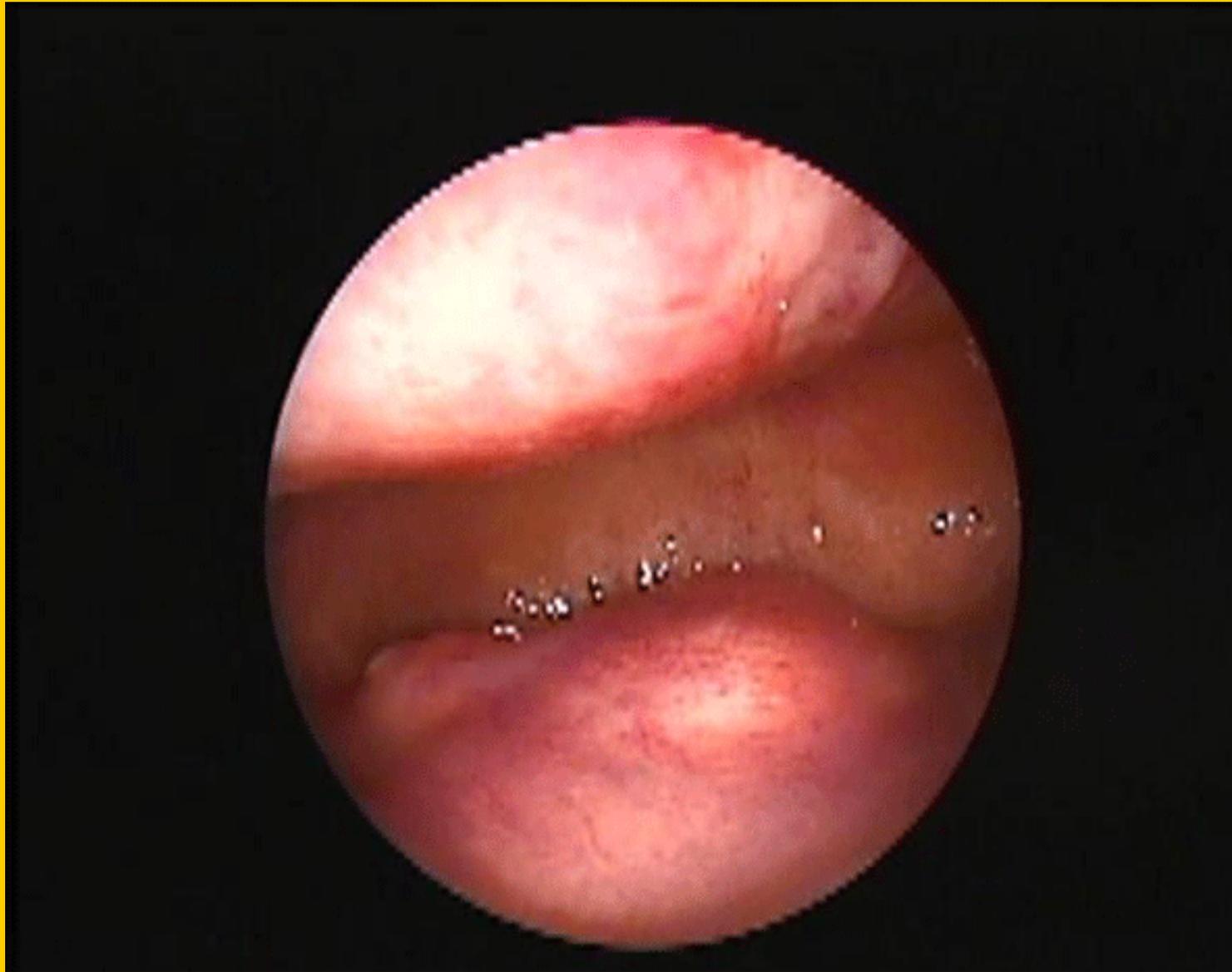

miomi a prevalente sviluppo intramurale (G 2)



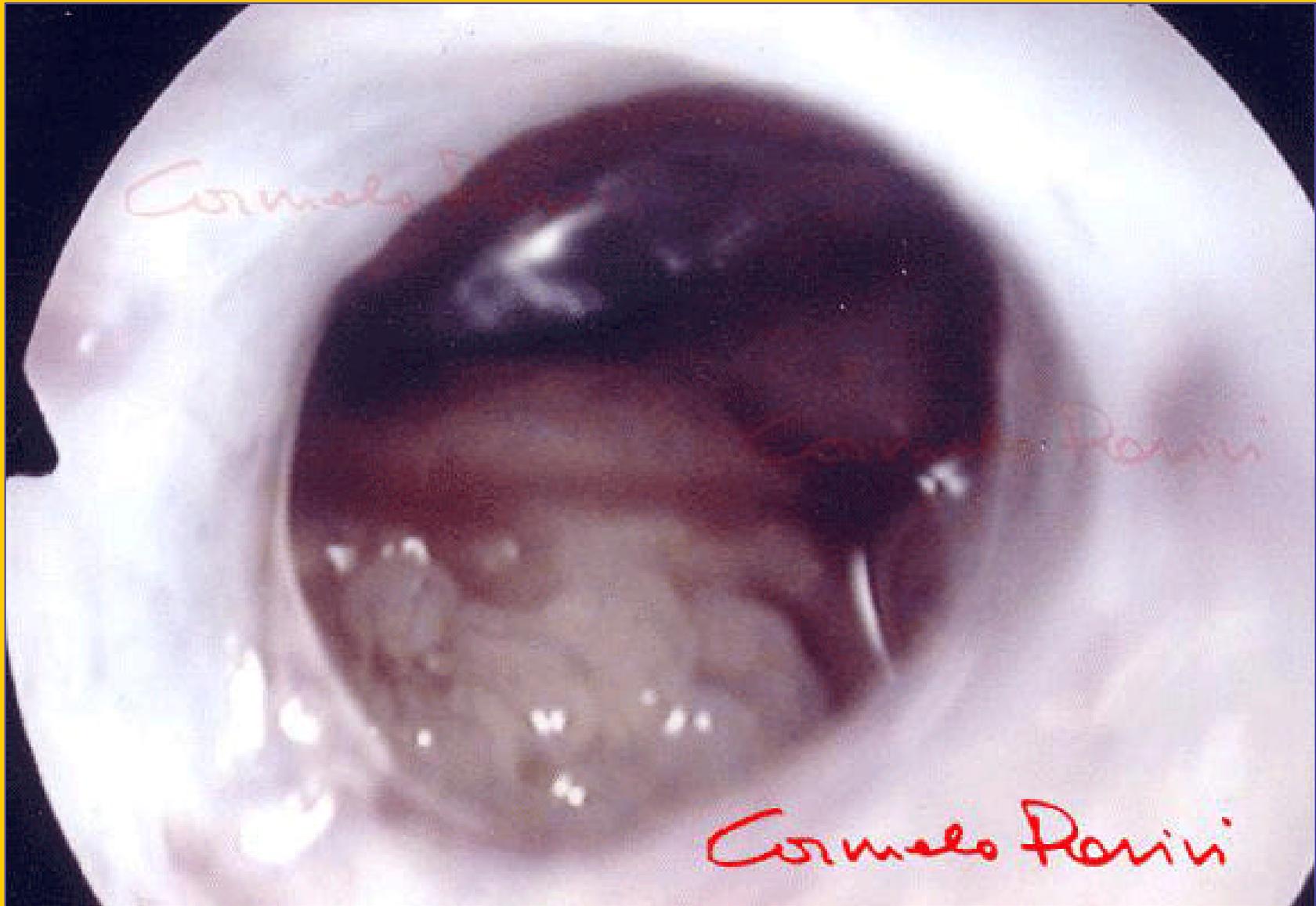

ca endometrio: neoformazione germogliante



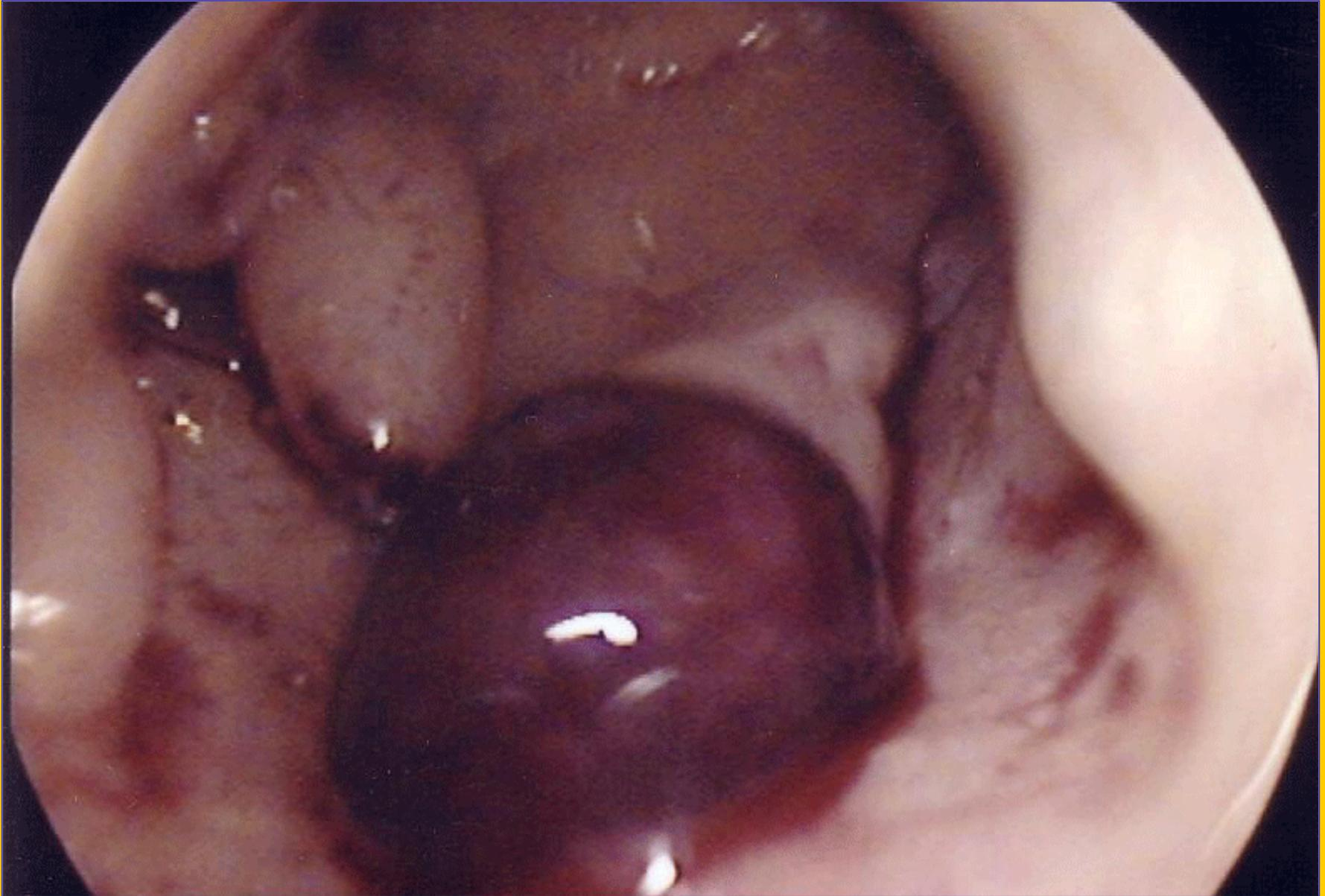

Polipo congesto e sanguinante



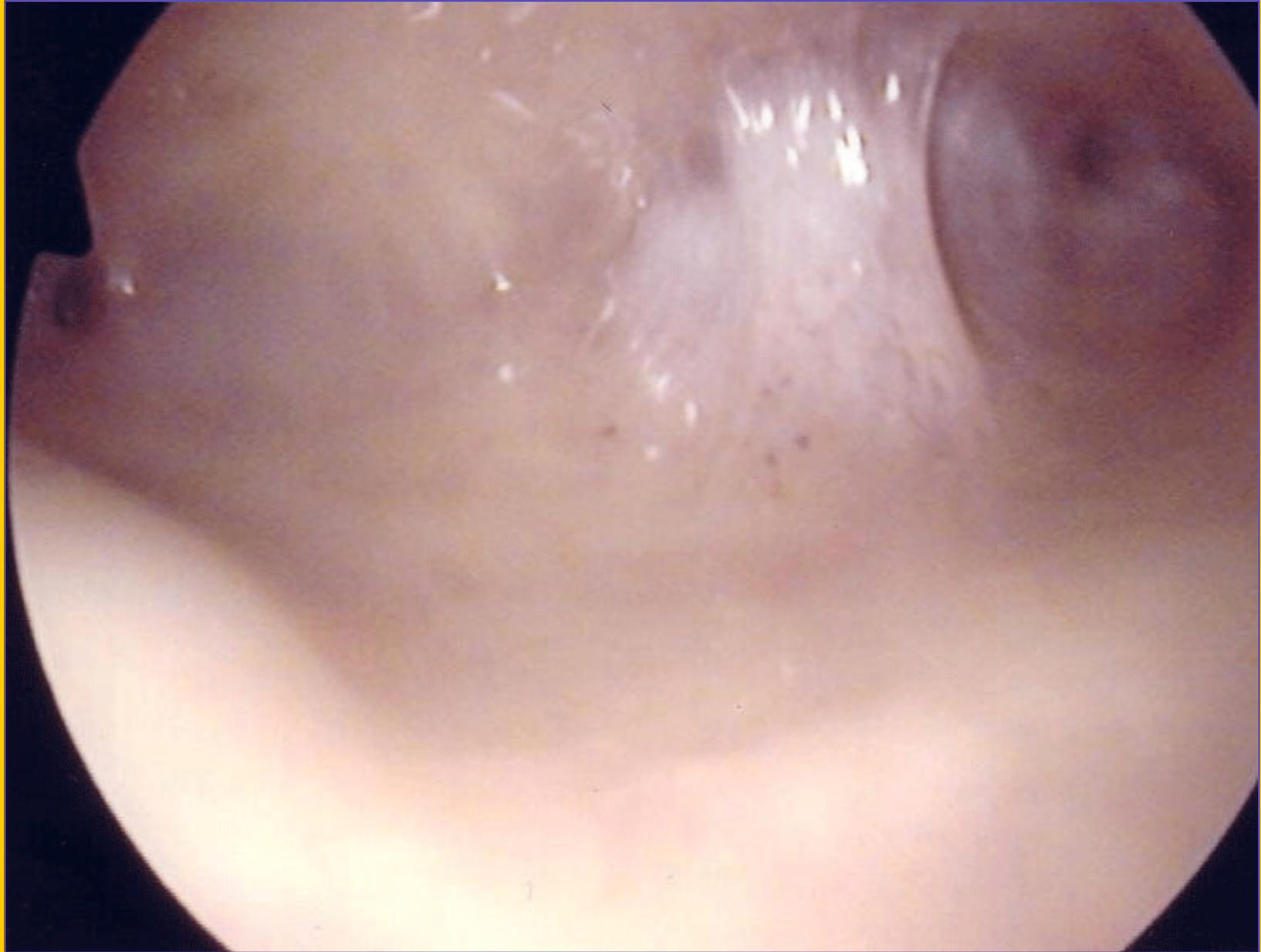

sinechia del fondo



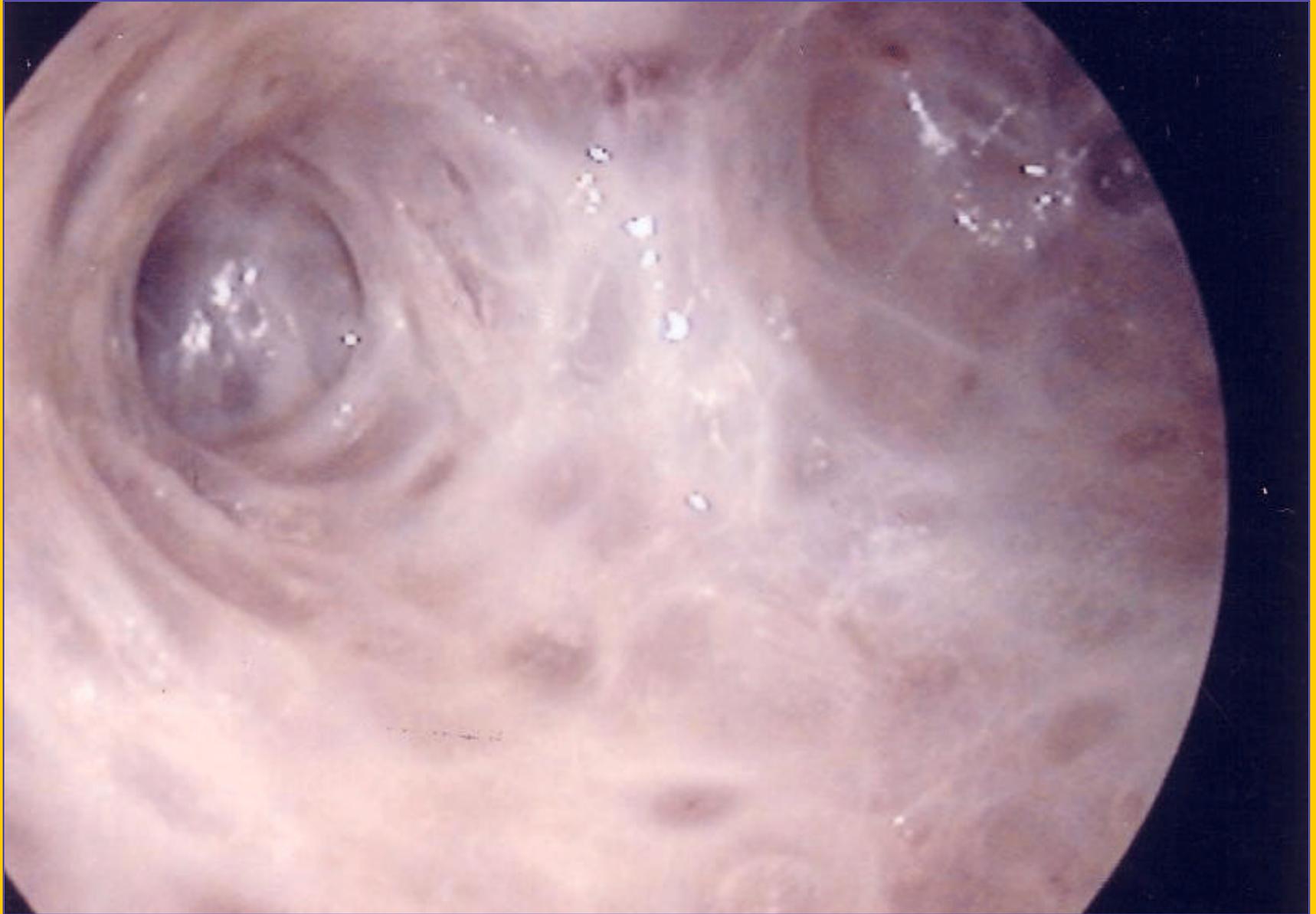

atrofia cistica